MTA: Boon to Apexification

Kaur H¹, Chaudhary S², Tangde P³

ABSTRACT

A significant problem associated with the endodontic treatment of necrotic teeth with open apices is achieving an acceptable seal in the apical area to allow compaction of root filling material. The procedure to create an apical barrier with a hard tissue at the root end is termed as Apexification. Calcium hydroxide is currently the most accepted material for the same. Because of the certain inadequacies associated with Calcium hydroxide Apexification, employing of an apical plug using MTA (Mineral Trioxide aggregate) has gained popularity in recent years. This article is thus an insight to the evolution and recent trends in Apexification.

Keywords: MTA, Apexification, Calcium hydroxide.

¹Reader Department of Paediatric Dentistry Kothiwal Dental College, Moradabad, Uttar Pradesh (INDIA)

²Professor and Head Department of Paediatric Dentistry Kothiwal Dental College, Moradabad, Uttar Pradesh (INDIA).

³Professor and Head Department of Public Health Dentistry Kothiwal Dental College, Moradabad, Uttar Pradesh (INDIA).

Contact Author

Dr. Harsimran Kaur drsim2006@yahoo.co.in

J Oral Health Comm Dent 2013;7(2)114-118

INTRODUCTION

anagement of young permanent tooth, either due to trauma (in anterior teeth) or caries (in posterior teeth), having immature roots pose a significant challenge for the dentist. Root completion in permanent teeth occurs approximately 3yrs after eruption of the teeth(1). Root development is through the continuous deposition of dentine and cementum by stimulation and differentiation of Hertwig's Epithelial Root Sheath (HERS) and surrounding undifferentiated progenitor cells(2). Interruption of this process by trauma or infection can lead to incomplete root development causing an open apex and a wide funnel shaped canal called as "blunder buss" canal (Figure 1) which impedes the possibility of obtaining a hermetic seal post obturation.

VITALITY OF HERS

HERS is particularly sensitive to trauma because of the degree of vascularity and cellularity in the apical region. It is evidenced that root formation, in the presence of HERS, can continue even with pulpal inflammation or necrosis(3). Thus utmost effort should be made to preserve HERS as it (4):

 Provides a source of undifferentiated mesenchymal cells which give rise to further hard tissue formation Protect against the in growth of periodontal ligament cells into the root canal, which otherwise can lead to intracanal bone formation and arrest of root development.

Clinical assessment requires (5,6)

- Thorough history of subjective symptoms,
- Careful clinical and radiographic examination

By summation of the above mentioned factors, an accurate clinical diagnosis of pulpal vitality should be made. When the pulp is deemed vital, apexogenesis can be

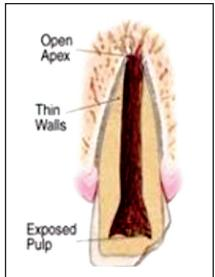

Figure 1: Young Permanent tooth

attempted else necrotic pulp condemns the tooth to apexication. (7, 8)

Apexification

Is defined as a method to induce a calcified barrier in a root with open apex or the continued apical development of an incomplete tooth with the necrotic pulp. (9)

Some of the conventional techniques for the management of teeth with open apex:

- Placement of a customized guttapercha cone with sealer at the apex(10)
- Placement of gutta-percha with sealer or zinc-oxide/eugenol short of the

apex(10)

- Paste fills(11)
- Peri-apical surgery(10,12)

Limitations of the above mentioned conventional techniques (5):

- The use of customized gutta-percha cones made the apical portion of the root wider than the coronal portion, hindering adequate condensation of the gutta-percha.
- Apicoectomy further reduces the root length resulting in an unfavourable crown root ratio.

CALCIUM HYDROXIDE

Originally introduced by Herman in 1930 as pulp capping agent, now been extensively used to accomplish apical closure due to its apparent ability to stimulate hard tissue formation(21). Calcium hydroxide can be mixed with a number of different substances (CMCP, distilled water, sterile saline, anesthetic solutions and recently chlorohexidine) to induce apical closure. Many studies have reported a high level of clinical success with the use of calcium hydroxide in combination with CMCP (22,23).

Heithersay and others have used calcium hydroxide in combination with methylcellulose (Pulpdent Corporation, Watertown, MA, USA), which has the advantage of decreased solubility in tissue fluids and a uniform physical consistency (24).

The relatively good success rate of calcium hydroxide has been attributed to the following properties: (a) the high pH; (b) the calcium ion;(c) the hydroxyl ion; and (d) the antibacterial effect (25).

MECHANISM OF CALCIUM HYDROXIDE

Holland *et al.* have demonstrated that the reaction of the periapical tissues to calcium hydroxide is similar to that of pulp tissue. Calcium hydroxide produces a multilayered necrosis with subjacent mineralization. Calcium is attracted to the area and mineralization of newly formed collagenous matrix is initiated from the calcied foci. Apparently, high pH of calcium hydroxide is an important factor in its ability to induce hard tissue formation.

The hard tissue barrier described by Ghose et al. as a cap, bridge or ingrown wedge, composed of cementum, dentin, bone or 'osteodentin. Serial sections showed that cementum formation proceeds from the periphery of the original apex towards the center in decreasing concentric circles. Histological examination reveals that the barrier is porous (5).

No of visits by Calcium Hydroxide: Controversy exists as to whether or how

EVOLUTION OF APEXIFICATION (5)

Proposed that	Author
Laceration of the periapical tissues until bleeding occurred might produce new vital vascularized tissue in the canal which 'may result in further development of the apex'	Nygaard-Ostby(1961)
Calcium hydroxide mixed with Camphorated parachlorophenol would induce the formation of calcified barrier across the apex.	Kaiser (1964)
Demonstration of apical closure using an antiseptic paste as a temporary filling material following root canal debridement.	Ball JS (1964) Holland R et al (1971)
Debridement of the root canal and removal of the necrotic pulp tissue and microorganisms along with a decrease in pulp space to be the critical factors in apexication.	McCormick et al. (1983)
The remnants of HERs, under favorable conditions, may organize the apical mesodermal tissue into root components.	Cooke and Robotham 1988
One visit Apexification	Morse DR et al 1990

Some of the agents used for Apexification process

Materials tested	Author	
tricalcium phosphate	Koenigs JF et al. (13)Roberts SC et al. (14) Coviello and Brilliant. (15)	
collagen-calcium phosphate gel	Nevins et al. (16)	
freeze dried bone	Rossmeisl R, Reader A, Mel R, et al. (17)	
freeze-dried dentin	Rossmeisl R, Reader A, Mel R, et al.(18)	
Calcium hydroxide	Schumacher and Rutledge. (19)	
MTA	Torabinejad and Chivian. (20)	

often the calcium hydroxide dressing should be changed. Chawla suggested that that it suffices to place the paste only once and wait for radiographic evidence of barrier (26). Abbot concluded that the ideal time to replace a dressing depends on the stage of treatment and the size of the foramen opening. This must be assessed for each individual tooth at each stage of development (27).

Disadvantages of Calcium Hydroxide:

- The treatment involves numerous visits over a prolonged period 3 to 21 months causing failure of patient's compliance.
- May also lead to a loss of temporary dressings and re-infection of teeth.
- More prone to cervical root fractures during or following treatment, due to thin dentinal walls in immature teeth as well as to weakened dental structure induced by calcium hydroxide (28).

To avoid these inconveniences, the use of new materials potentially inducing mineralisation such as Mineral Trioxide Aggregate (MTA) was suggested (29).

MTA

First introduced in 1993 and received Food and Drug Administration (FDA) approval in 1998 (5).

Composition

MTA is presently available in two colours: an original grey and a newer white. White Pro-Root was introduced as an aesthetic improvement over the original grey MTA. Both the materials are available in the form of a biocompatible, hydrophilic powder that sets in the presence of moisture consisting of (30):

- Tricalcium silicate
- Tricalcium aluminate
- Tetracalcium aluminoferrite(absent in white MTA)
- Calcium sulphate dihydrate
- Silicate oxide and other mineral oxides
- Bismuth oxide powder (for radio opacity)

PHYSICAL PROPERTIES (30) pH

Similar pH of MTA (12.5 at 3hrs) to that of calcium hydroxide, contributes to its inductive potential and the resultant hard tissue formation.

Sealing ability and marginal adaptation

MTA has shown superior results in studies regarding quality of apical seal for different retrograde materials through degree of penetration by dyes, radioisotope, bacterial, electro-chemical means, ûuid ltration techniques. The superior sealing ability of MTA is due to the setting expansion it undergoes in moist environment.

Compressive strength

Has a relatively low compressive strength; however, this does not compromise its success as it is used in situations that experience low compressive forces.

Biocompatibilty

Material analysis of MTA showed it to be divided into calcium oxide and calcium phosphate (Koh *et al* 1997). The scanning electron microscopic studies revealed that amorphous calcium phosphate showed maximum ingress and growth of cells. Thus concluded that MTA offers a biological substrate the change in cell behaviour, that stimulated growth over MTA.

Inductive potential

Torabinejad *et al.* prepared premolars to receive gutta-percha root-filling which were left to contaminate by open access followed by resection of root and retrograde fillings with MTA or amalgam. Histologic findings at 10-18 weeks post-surgery confirmed the formation of cementum exclusively over the root ends with MTA, which included the MTA itself. This led to the conclusion that MTA could be used as a root end filling.

Cytotoxicity

An *in vitro* study by Osorio *et al.*(1998), compared different root canal sealers and root end filling materials using two assay systems and two different mammalian fibroblast cell line. Among the materials tested, MTA was the least cytotoxic in the cell culture tests.

MANIPULATION

It is currently dispensed as powder, in 1g sachets to be stored in a dry environment. Pro Root R MTA is mixed immediately before its use in a ratio of 3:1 powder to sterile water ratio which results in hydration (pH 12.5), setting in approximately four hours. The manufacturers recommend mixing the powder with water for one minute to ensure hydration of all particles. A thick creamy consistency is recommended. If the area of application is too wet, a piece of foam can be applied to remove extra moisture. The mix can be carried to the site with plastic or metal instruments (31).

CLINICAL APPLICATIONS (30)

- Root-end filling material or
- Repair of a root perforation.
- Pulp capping
- One visit apexication (Figure 2-4)

Morse *et al.* dened one-visit apexication as the non-surgical condensation of a biocompatible material into the apical end of the root canal, to establish an apical stop that would enable the root canal obturation immediately (32).

Witherspoon and Ham asserted that MTA provides scaffolding for the formation of

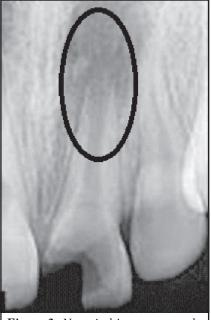

Figure 2: Non vital immature tooth

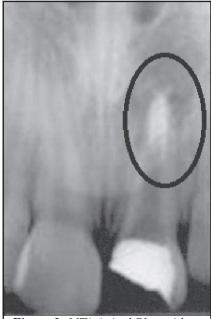

Figure 3: MTA Apical Plug with open Apex

hard tissue and the potential of a better biological seal and considered it as an effec as an alternative to calcium hydroxide apexication for immature permanent teeth. Furthermore, the potential for fractures of immature teeth with thin roots is reduced, as a bonded core can be placed immediately within the root canal (33).

Properties of MTA favouring Apexification

The deposition of hard tissue over the material (MTA) is related to its features such as:

• The capacity to attract blastic cells

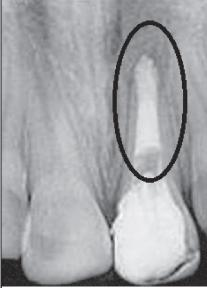

Figure 4: Obturation after MTA apexification

- To promote a favourable environment for cementum formation
- The stimulus to adhesion and cell proliferation
- Stimulus to expression of alkaline phosphatase by fibroblasts
- Osteocalcin and other interleukins by osteoblasts.

Type of barrier formed

The barrier formed by MTA has been identified as two distinct continuous layers, without precise limits between them. The outermost layer, towards the periodontal ligament, is irregular, more compact and with few included cells. The innermost layer, facing the MTA, is irregular and with frequent gaps with cell and tissue inclu-

sions(34).

MODIFIED MATRIX CONCEPT

In some cases with wide open apices, adequate condensation of MTA is difficult to achieve as the material might extrude beyond the apex. Therefore an apical matrix is used for the controlled placement of MTA to a desired level. Various biocompatible materials that have been tried as apical matrix in the past include: tricalcium phosphate, collagen calcium phosphate, osteogenic protein-1, bone growth factor and oxidized cellulose etc. (36).

FUTURE PROSPECTS

Apexication contrasts with apexogenesis in terms of its inability to obtain apical maturation and normal root thickness. Recently, two new clinical concepts have emerged. One involves a revitalization approach to achieve tissue generation and regeneration. In this method, new living tissue is expected to form in the cleaned canal space, allowing continued root development in terms of both length and thickness. The other is the active pursuit of pulp/dentine regeneration via tissue engineering technology to implant or re-grow pulps. Although the technology is still at its infancy, it has the potential to benet immature pulpless teeth by allowing continued growth and maturation. With this understanding, it may be predicted that apexication will become less needed in years to come (37).

CONCLUSION

Some traditional treatment options like calcium hydroxide have stood the test of time but the inconveniences associated with the same paved the way for MTA, which has shown to be a very effective for sealing immature root canals with open apices that could otherwise impose technical challenges in obtaining adequate obturation. MTA thus has appeared as a boon for management of young permanent teeth.

REFERENCES

- Bhasker SN. Orban's oral histology and embryology, 11th ed. St. Louis: Mosby-Year Book; 1991.
- 2. Andreason JO, M Torabinejad, RD

COMPARISON OF CALCIUM HYDROXIDE AND MTA (35)

	Calcium Hydroxide	MTA
No of visits	Numerous	Single visit or 2-3 visits
Type of barrier formed	Porous	Hermetic seal at the apex
Risk of cervical fracture	Present	Not present
Duration of treatment	5-21 months	Single visit
Patient compliance	Less	Better
Cost	Lost income due to missing work for more appointments	More initial cost but overall cost is less because of less appointments

- Finkelman. Response of oral tissues to trauma in Anderason JO, Anderason FM. Textbook and the color atlas of traumatic dental injuries to the teeth. Third edition, Munksgaard. Chapter 2, p. 77-133.
- Andreasen JO, Hjorting-Hansen R. Intraalveolar root fractures: radiographic and histologic study of 50 cases. *J Oral Surg* 1967;25:414–26.
- Andreasen JO, Borum MK, Andreasen FM. Replantation of 400 avulsed permanent incisors. Endod Dent Traumatol 1992;8:45–55.
- 5. Rafter M. Apexication: a review. *Dent Traumatol* 2005;**21**:1–8.
- Clinical Guidelines. Guidelines on pulp therapy for primary and immature permanent teeth. Reference Manual V33/ no 6/212-219.
- Klein H. Pulp response to an electric pulp stimulator in the developing permanent anterior dentition. J Dent Child 1978; 45:23–25.
- Hyman JJ, Cohen ME. The predictive value of endodontic diagnostic tests. *Oral* Surg 1984;58:343–46.
- American Association of Endodontists. Glossary of endodontic terms, 7th edn. Chicago: American Association of Endodontists; 2003.
- Morse DR, Larnie J, Yesilsoy C. Apexication: review of the literature. Quintessence International 1990;21(7): 589-96.
- Friend LA. Treatment of immature teeth and non-vital pulps. J Br Endod Soc 1967;1:28–33.
- 12. Ingle JI. Endodontics. Philadelphia: Lea and Febiger; 1965:504.
- Koenigs JF, Heller AL, Brilliant JD, Mel PC, Driskell TD. Induced apical closure of permanent teeth in adult primates using resorbable form of tricalcium phosphate ceramic. J of Endodontics 1975;1:102– 06
- Roberts SC, Brilliant JD. Tricalcium phosphate as an adjunct to apical closure in adult permanent teeth. *Journal* of Endodontics 1975;1:263–69.

- Coviello J, Brilliant JD. A preliminary clinical study on the use of tricalcium phosphate as an apical barrier. *J of Endodontics* 1979:5:6-13.
- Nevins A, Finkelstein F, Laporta R, Borden BG. Induction of hard tissue into pulpless open-apex teeth using collagen calcium phosphate gel. *J of Endodontics* 1978; 4:76–81.
- Rossmeisl R, Reader A, Mel R, et al. A study of freeze-dried (lyophilized) cortical bone used as an apical barrier in adult monkey teeth. J of Endodontics 1982; 8:219–26.
- Rossmeisl R, Reader A, Mel R, et al. A study of freeze-dried dentin used as an apical barrier in adult monkey teeth. *Oral* Surgery 1982;53:303–310.
- 19. Schumacher JW, Rutledge RE. An alternative to Apexification. *Journal of Endodontics*1993;19:529-531.
- 20. Torabinejad M, Chivian N. Clinical applications of Mineral Trioxide aggregate. *Journal of Endodontics* 1999:**25**:197-205.
- 21. Fidel RA, Carvalho RG, Varela CH, Letra A, Fidel SR. Complicated crown fracture: a case report. *Brazalian Dental Journal* 2006;**17**:83-86.
- 22. Steiner JC, Dow PR, Cathey GM. Inducing root end closure of non-vital permanent teeth. *Journal of Dentistry for Children* 1968;**35**:47–54.
- Van Hassel HJ, Natkin E. Induction of root end closure. *Journal of Dentistry for Children* 1970;37:57–59.
- 24. Heithersay GS. Calcium hydroxide in the treatment of pulpless teeth with associated pathology. *Journal of British Endodontic Society* 1975;8:74–93.
- 25. Beena S, Chandrashekhar L. Traditional Method of an Open Apex in Maxillary Central Incisor. *Journal of Dental sciences and Research* **2**(2):1-5.
- Chawla HS. Apical closure in a non-vital permanent tooth using one calcium hydroxide dressing. *Journal of Dentistry* for Children 1986;53:44–47.
- 27. Abbot P. Apexication with calcium

- hydroxide when should the dressing be changed? The case for regular dressing changes. *Australian Endodontic Journal* 1998;**24**:27–32.
- 28. Beslot-Neveu, et al. Mineral trioxide aggregate versus calcium hydroxide in apexification of non vital immature teeth: Study protocol for a randomized controlled trial. Trials 2011;12:174.
- 29. Schwartz RS, Mauger M, Clement DJ, Walker WA. Mineral trioxide aggregate: a new material for endodontics. Journal of American Dental Association 1999;130(7):967-975.
- 30. Gaitonde P, Bishop K. Apexication with Mineral Trioxide Aggregate: an overview of the material and technique. *European Journal of Prosthodontics and Restorative Dentistry* **15**(1):41-45.
- Torabinejad M, Hong, McDonald F, Pittford TR. Physical and chemical properties of a new root-end lling material. *Journal of Endodontics* 1995;21(7):349-53.
- 32. Morse DR, O'Larnic J, Yesilsoy C. Apexication: review of the literature. *Quintessence International* 1990; **21**:589–98.
- Maroto M, Barberia E, Planells P, Vera V. Treatment of a non-vital immature incisor with mineral trioxide aggregate (MTA). Dental Traumatology 2003;19:165–69.
- 34. Felippe WT, Felippe MCS, Rocha MJC. The effect of mineral trioxide aggregate on the apexication and periapical healing of teeth with incomplete root formation. *International Endodontic Journal* 2006;39:2–9.
- El-Meligy OA, Avery DR. Comparison of apexification with mineral trioxide aggregate and calcium hydroxide. Pediatric Dentistry 2006;28(3):248-53.
- Kathuria A, Chaudhry S, Talwar S, Verma M. Management of immature mandibular second molar using MTA and PRF membrane barrier. *Journal of Clinical and Experimental Dentistry* 2011;3(5):e487-90
- 37. Huang GTJ. Apexication: The beginning of its end. *International Endodontic Journal* 2009:1-12.